

Bethlem - Myopathie

Home
Symptoms
Diagnosis
Trend
Therapy
Aid
Pictures
About us
Contact
Questionnaire



Contractures of finger flexors are clearly visible. The fingers cannot be stretched.



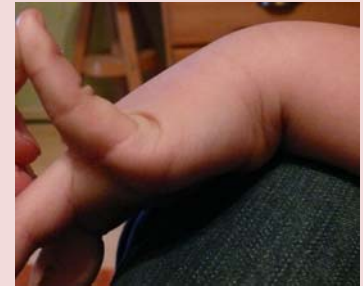

Hyperflexibility of joints with flexed wrist joint.



The upper body is not erect in an upright sitting position due to shortening of the hamstrings. Even here the fingers cannot be stretched. The feet can scarcely be brought into a 90-degree angle to the body (pes equinus).



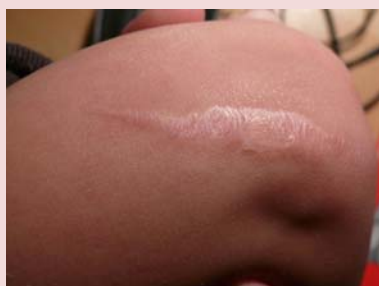

Poor scar healing is evident.